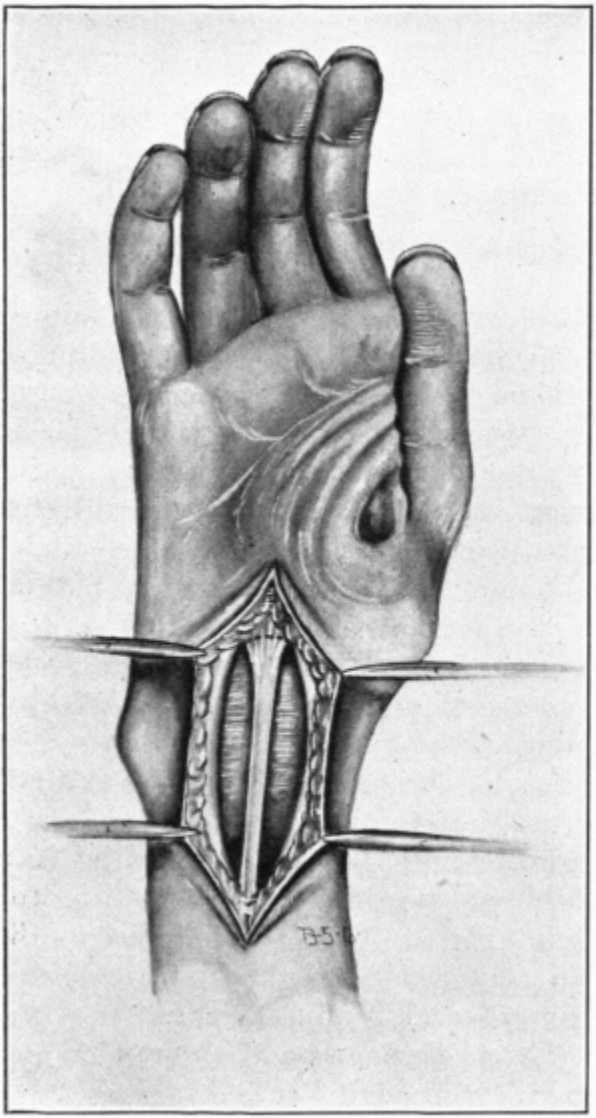

FIG. 187.—Tendon transplant for restoring opponens position and function to the thumb in intrinsic hand muscle paralysis; exposure of palmaris longus tendon