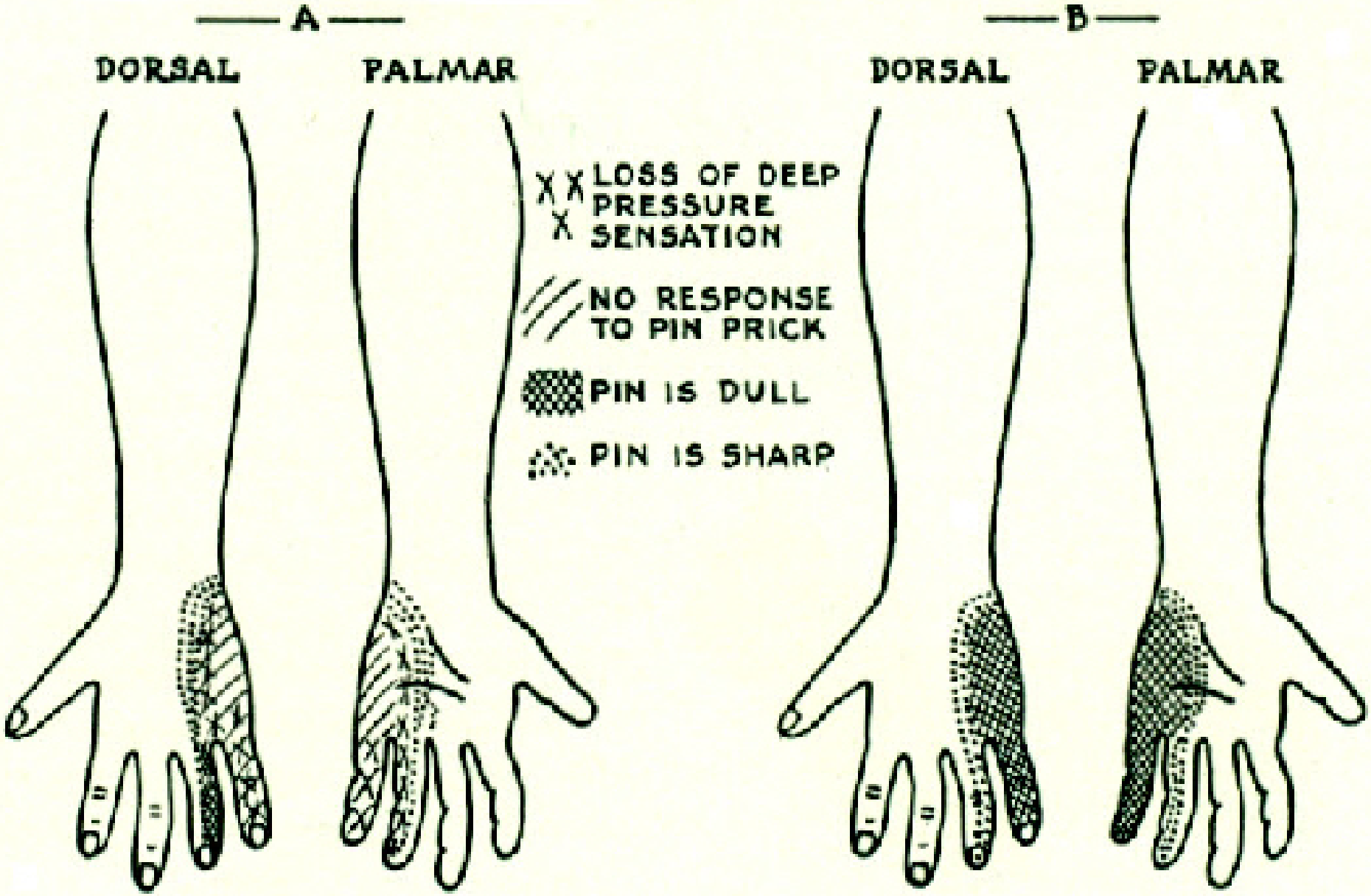

FIG. 91.—Case 10: Nerve readings made (A) before and (B) 12 months after suture of the ulnar nerve