

PLANTAR

DORSAL

LATERAL

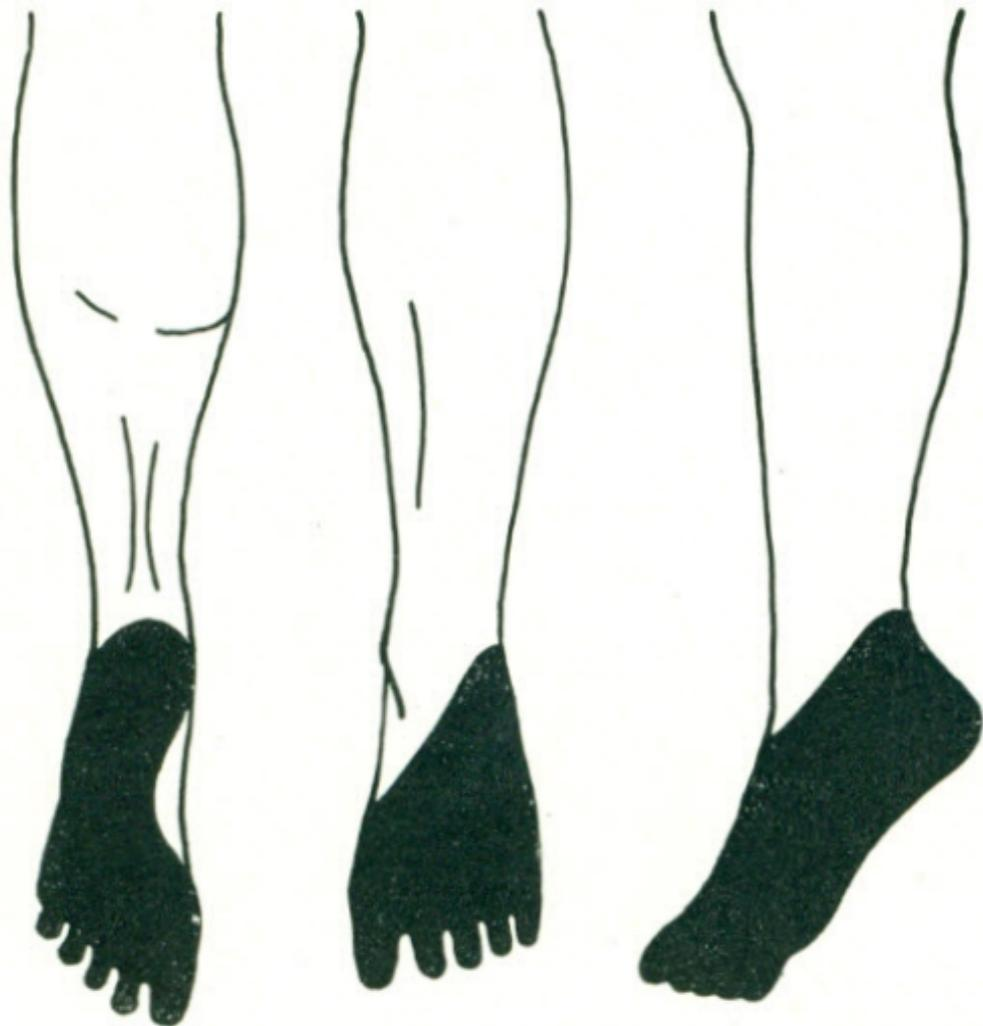

FIG. 93.—Case 12: Nerve readings made before suture of sciatic nerve; deep pressure sensation absent in shaded area