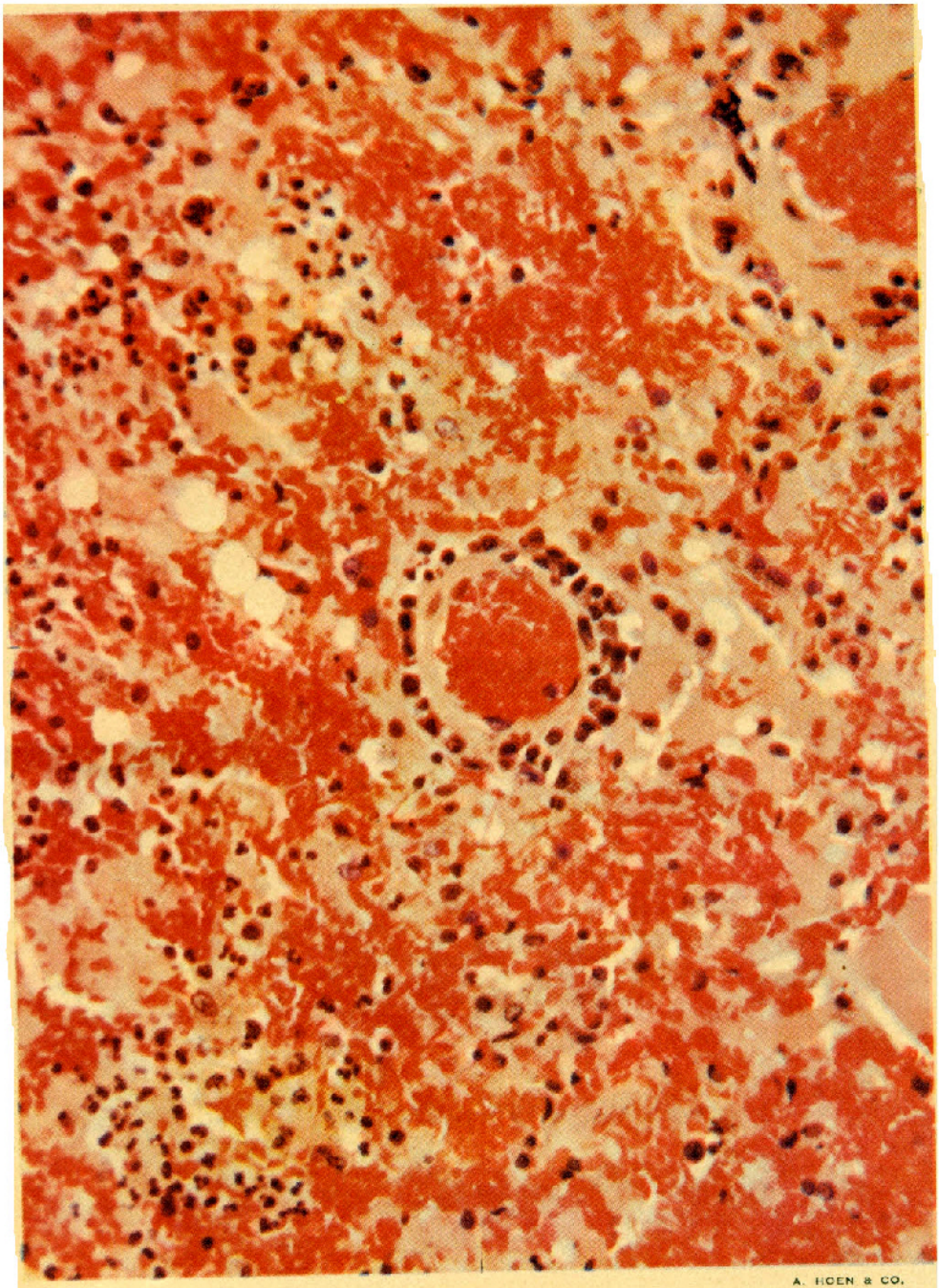

A. HOEN & CO.

PERIVASCULAR ADVENTITIAL PROLIFERATION AND INFILTRATION.

Hemorrhagic peribronchiolar pneumonia.

Accession 1049, Army Medical Museum. Weigert hematoxylin, picro-eosin stain. Autochrome.