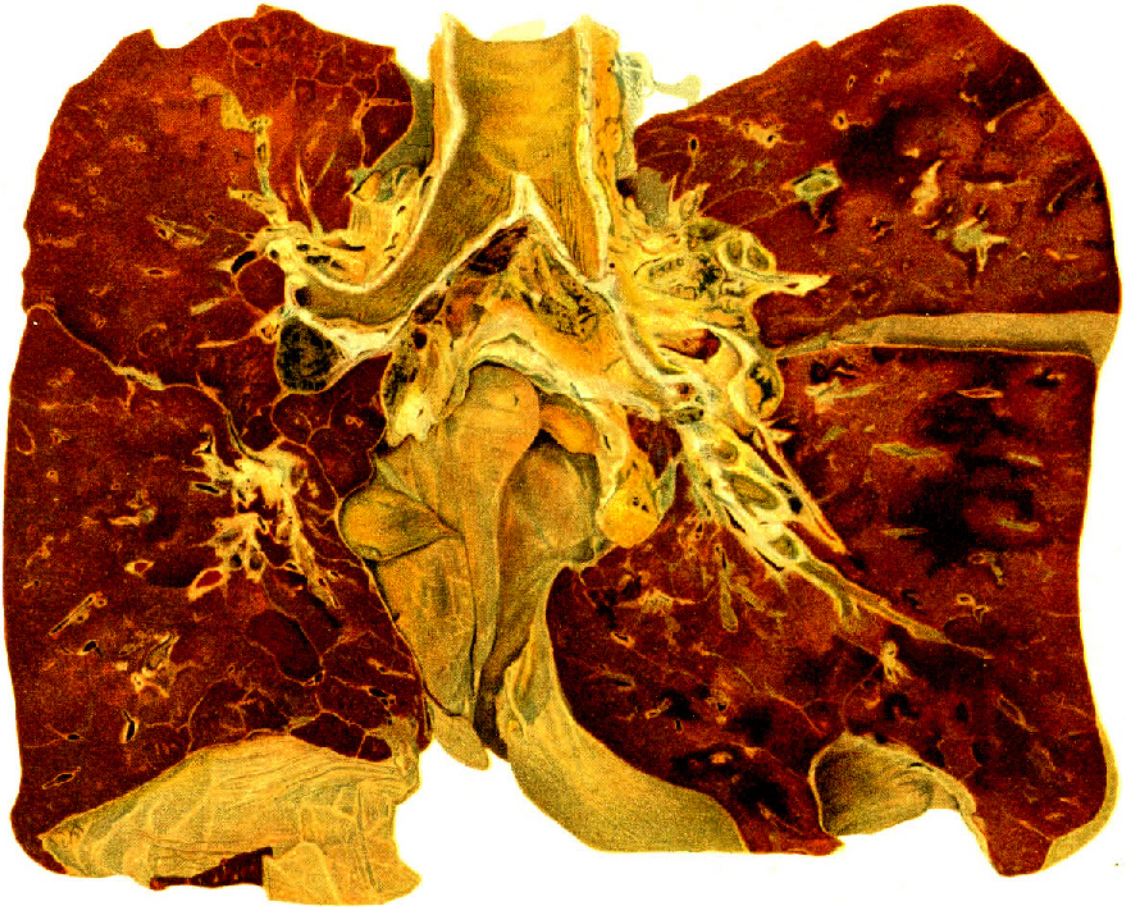

DIFFUSE, HEMORRHAGIC PNEUMONIA.

Streptococcus hemolyticus infection following influenza. Beginning consolidation.

Accession 2696, Army Medical Museum. Colored photograph.