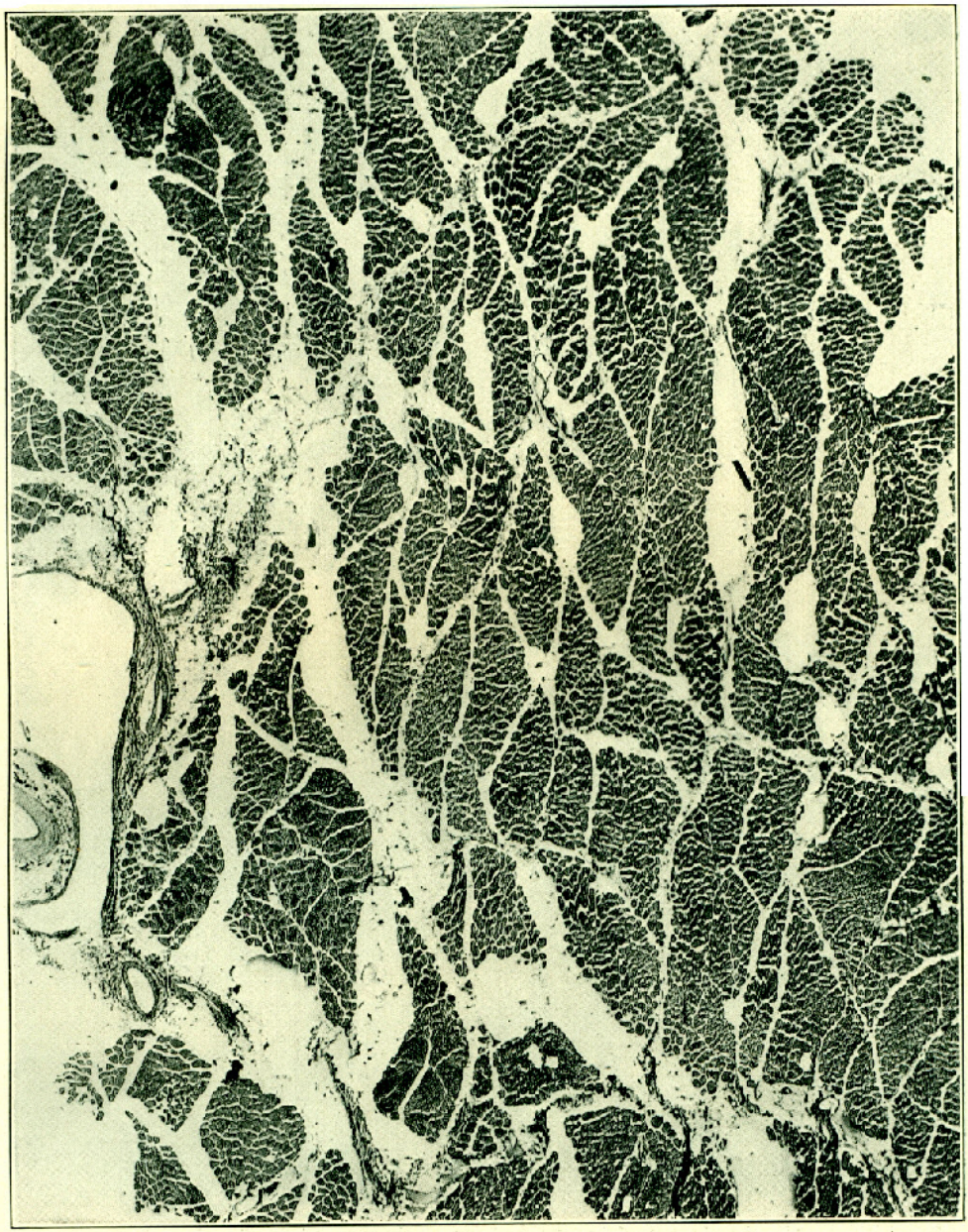

FIG. 205.—Section through muscles invaded by gas. The bulk of this gas is between muscle bundles and there is a marked distention of the perivascular lymphatics. Accession number 4708, Army Medical Museum. Negative number 46227. Hematoxylin and eosin stain; × 26