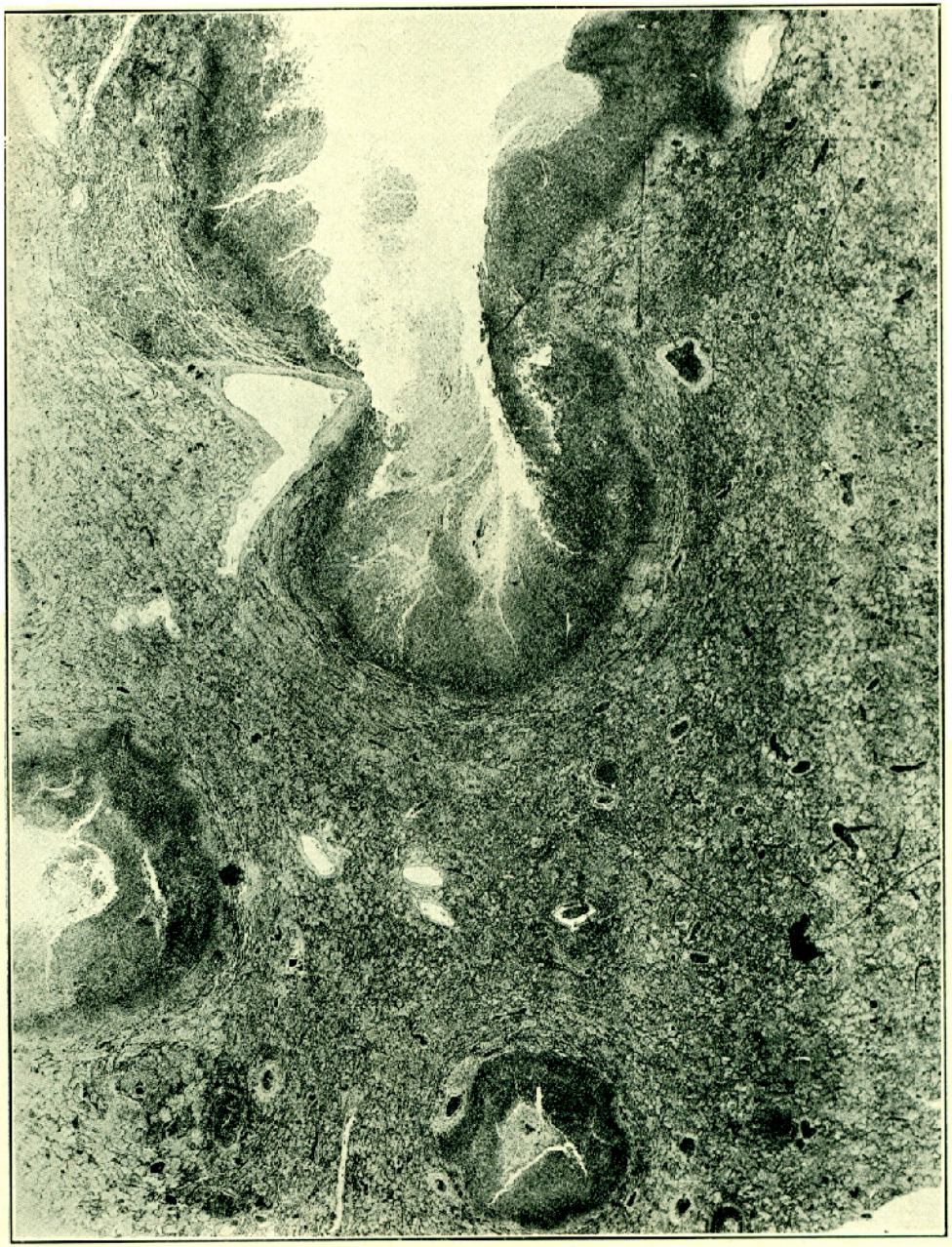

FIG. 156.—Staphylococcus pneumonia. Abscesses arising in the bronchioles, extending outward. Intervening tissue shows seropurulent exudate. Black masses in pus are grouped staphylococci. Acession number 1141, Army Medical Museum. Negative number 46201. Hematoxylin and eosin stain; × 14