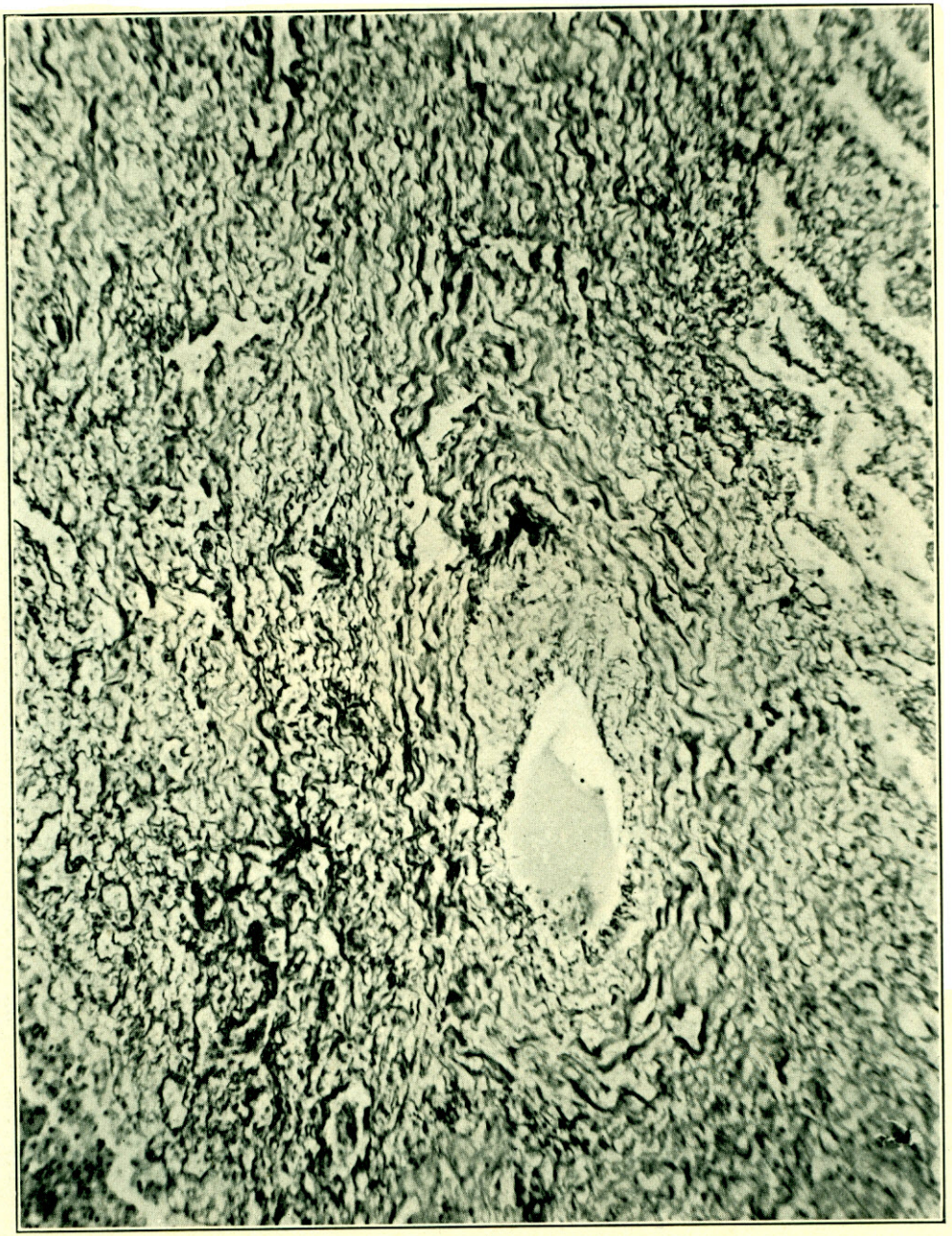

FIG. 154.—Advanced fibrosis in an interlobular septum, showing interstitial lymphangitis, collagenous fibers wavy and gray; reticulum fibrils black. Accession number 3042, Army Medical Museum. Negative number 45901. Reticulum stain; × 147