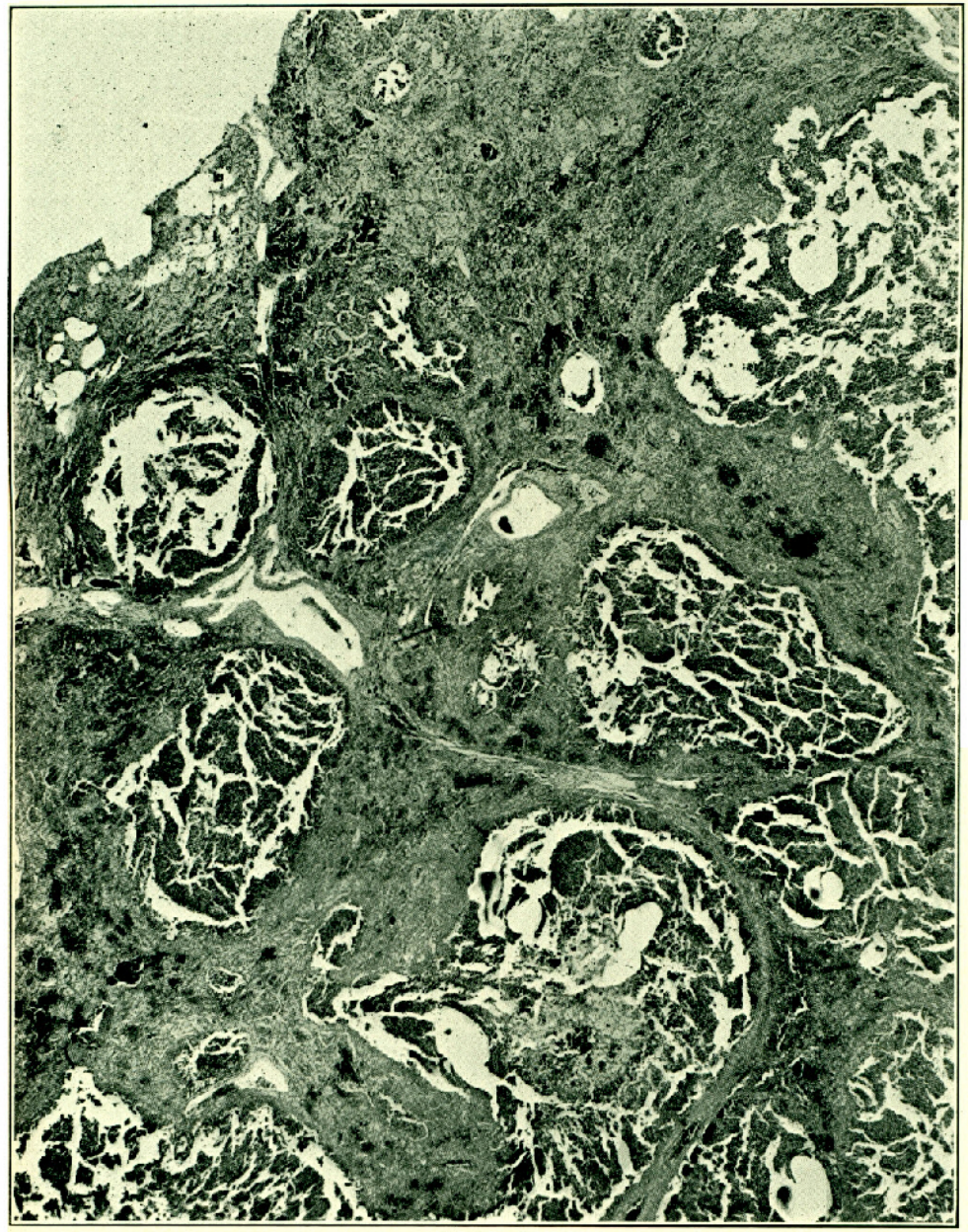

FIG. 127.—Late stage in a pneumonia due to hemolytic streptococcus, showing abscess formation in the tissue, the abscesses representing lobules. The interlobular septa are markedly thickened with fibrous connective tissue. Death from empyema. Accession number 3057, Army Medical Museum. Negative number 45177. Hematoxylin and eosin stain; × 14