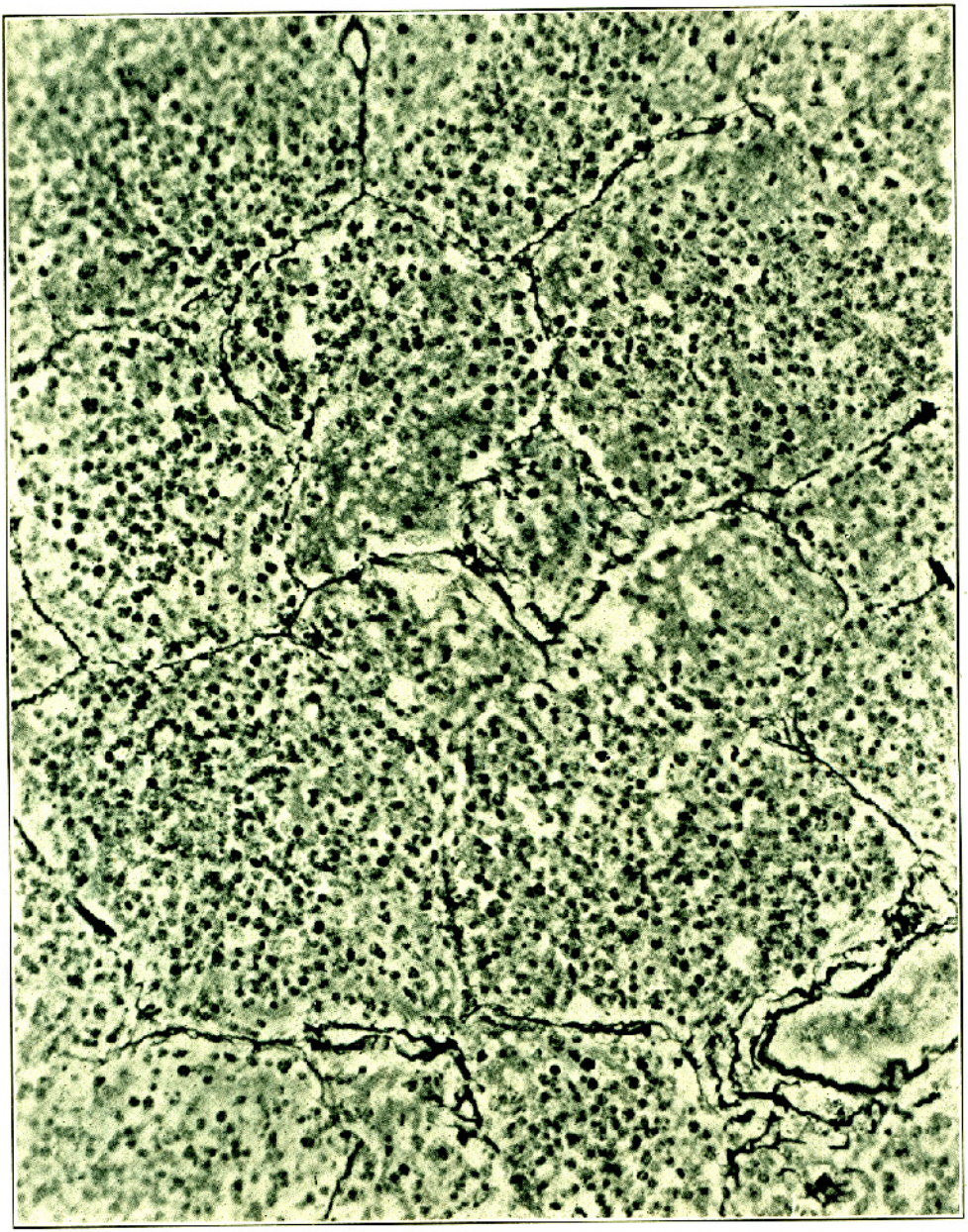

FIG. 6.—Lung in gray hepatization, showing compression of the alveolar walls and capillaries. Accession number 3115, Army Medical Museum. Negative number 45562. Reticulum stain; × 250